



Armed Forces College of Medicine

Anatomy department





FEMORAL TRIANGLE



INTENDED LEARNING OBJECTIVES (ILO)



- Enumerate boundaries and contents of femoral triangle
- Describe the boundaries, contents and function of femoral sheath
- Describe the site, diameter, function and surgical significance of femoral canal
- Define femoral hernia and its direction
- Describe root value, origin, course and branches of femoral nerve
- Describe beginning , course , termination and branches of femoral artery
- Describe beginning , course , termination and tributaries of femoral vein

Femoral Triangle



- **Definition:**

A triangular depressed area situated in the upper part of the medial aspect of the thigh just below the inguinal ligament

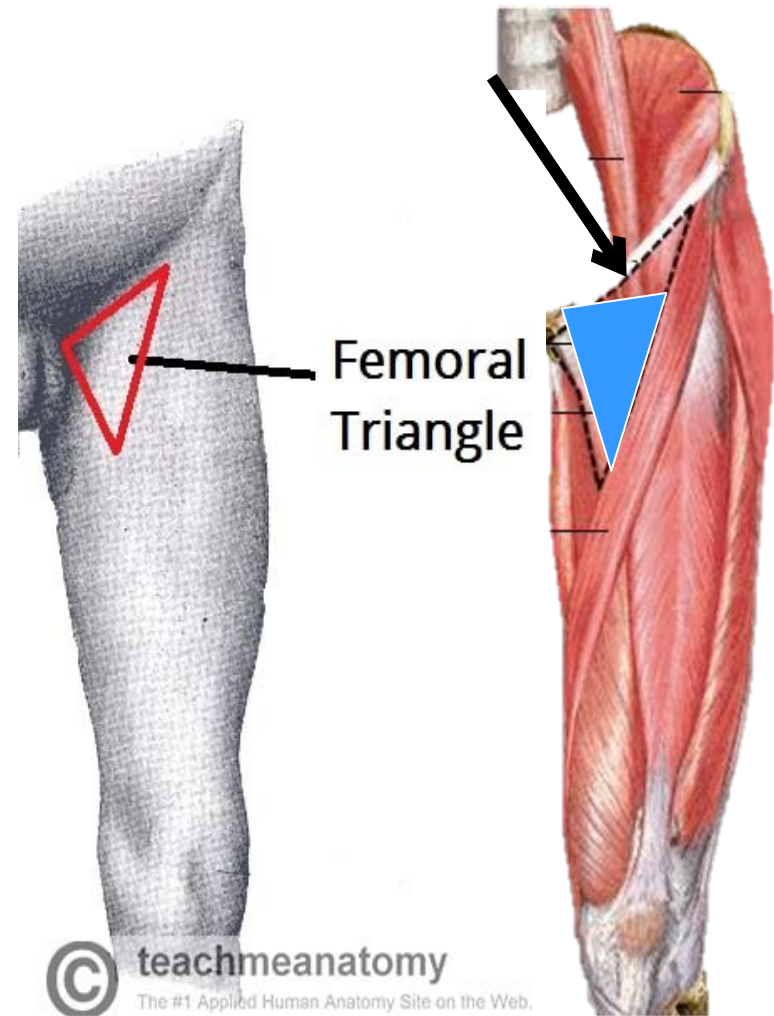

Femoral Triangle



Shape & Borders:

Triangular in shape



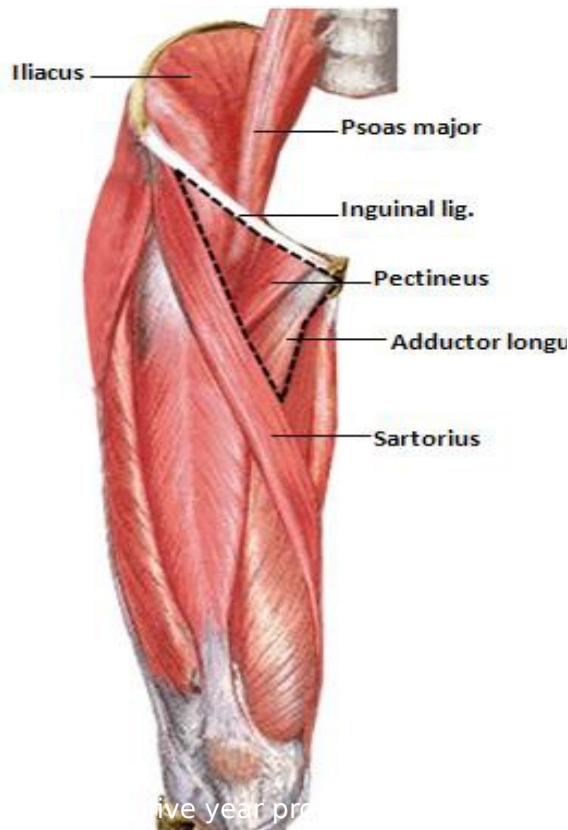

Boundaries of Femoral triangle

Medial border of
Sartorius – lateral
boundary

Inguinal ligament - Base

Medial border of
Adductor longus- medial
boundary

Apex

Femoral Triangle

Apex :

**meeting of medial
& lateral
borders**



**is continuous
below with
adductor canal**



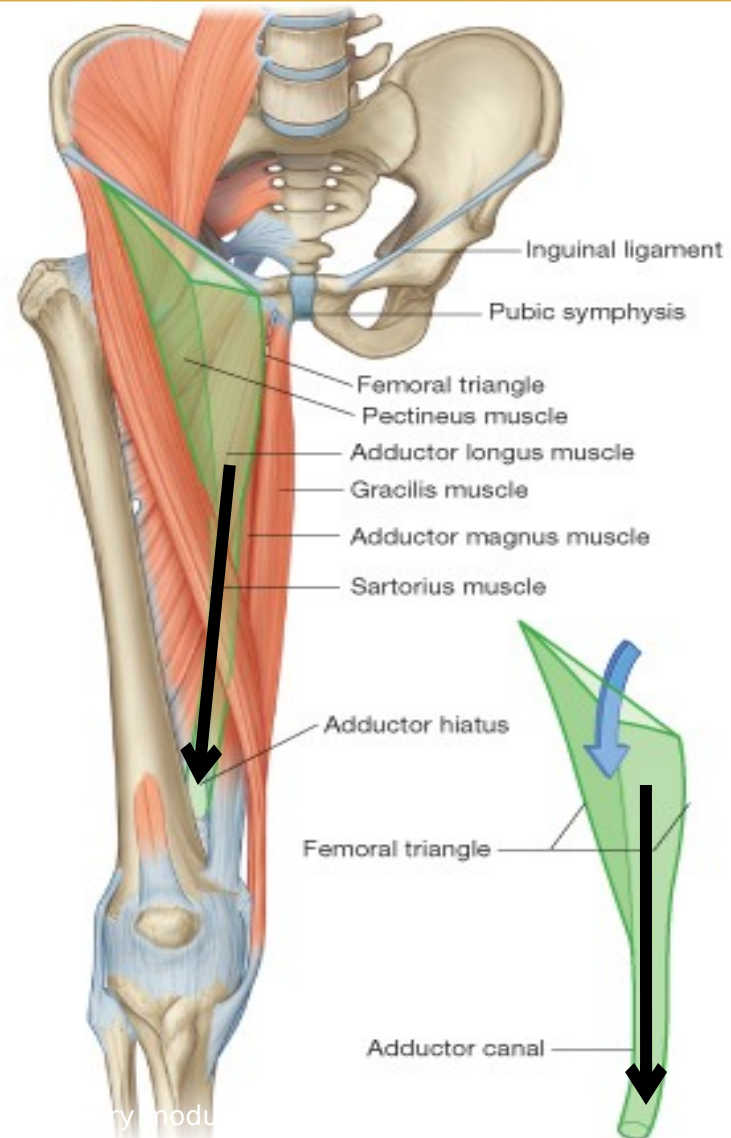

Femoral Triangle



Floor of Femoral Triangle

**Adductor longus
m**

Pectineus muscle.

Psoas major muscle.

Iliacus



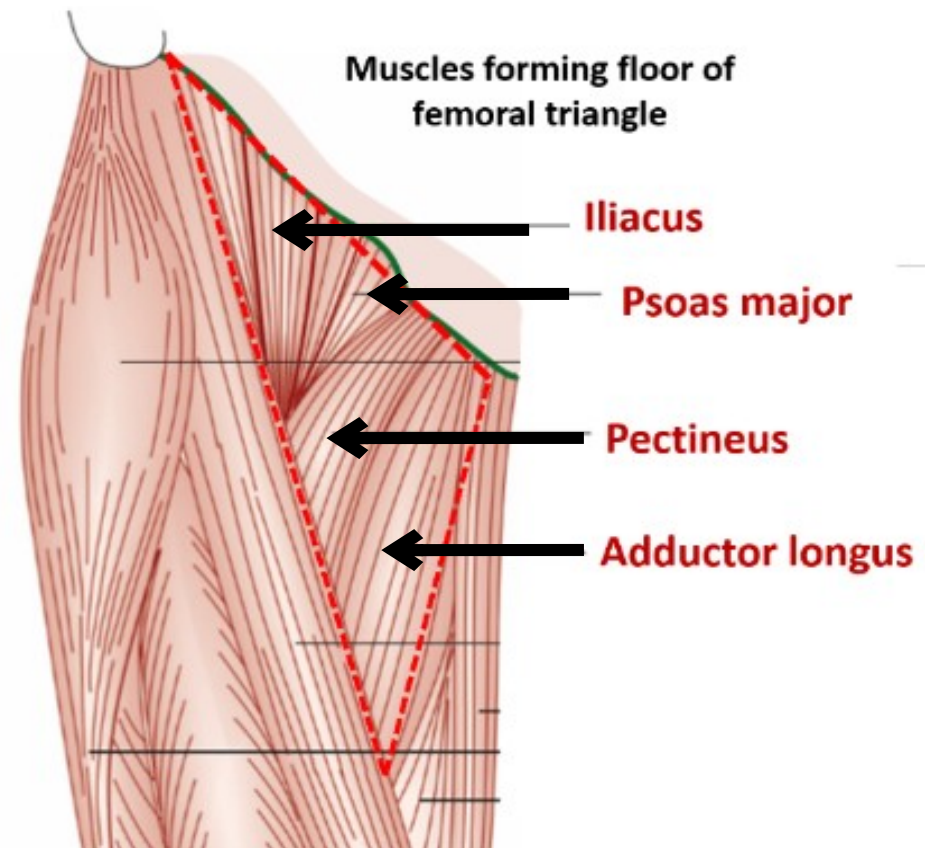

Femoral Triangle



Identify borders and floor of femoral triangle ?

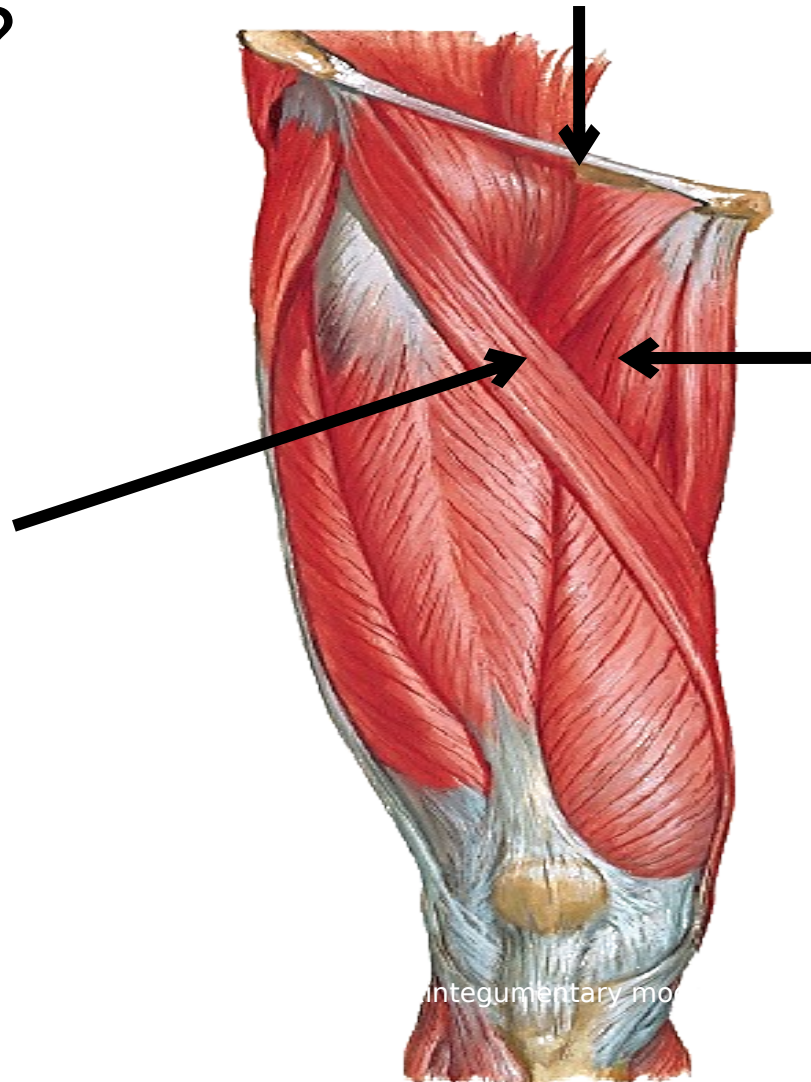

Integumentary mo

Femoral Triangle



Identify borders and floor of femoral triangle ?



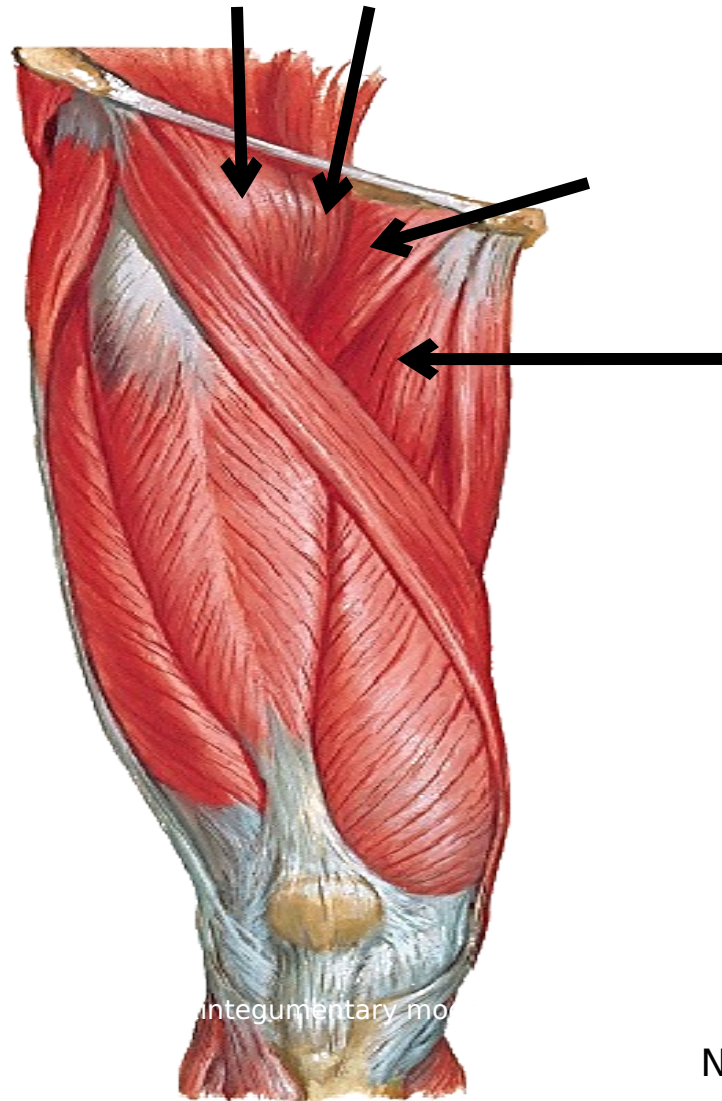

Integumentary mo

Femoral Triangle



Roof of Femoral Triangle

1- Skin

2- Superficial fascia

- Superficial inguinal LNs
- Great saphenous vein
- Cutaneous nerves
- Superficial branches of femoral artery

3- Deep fascia



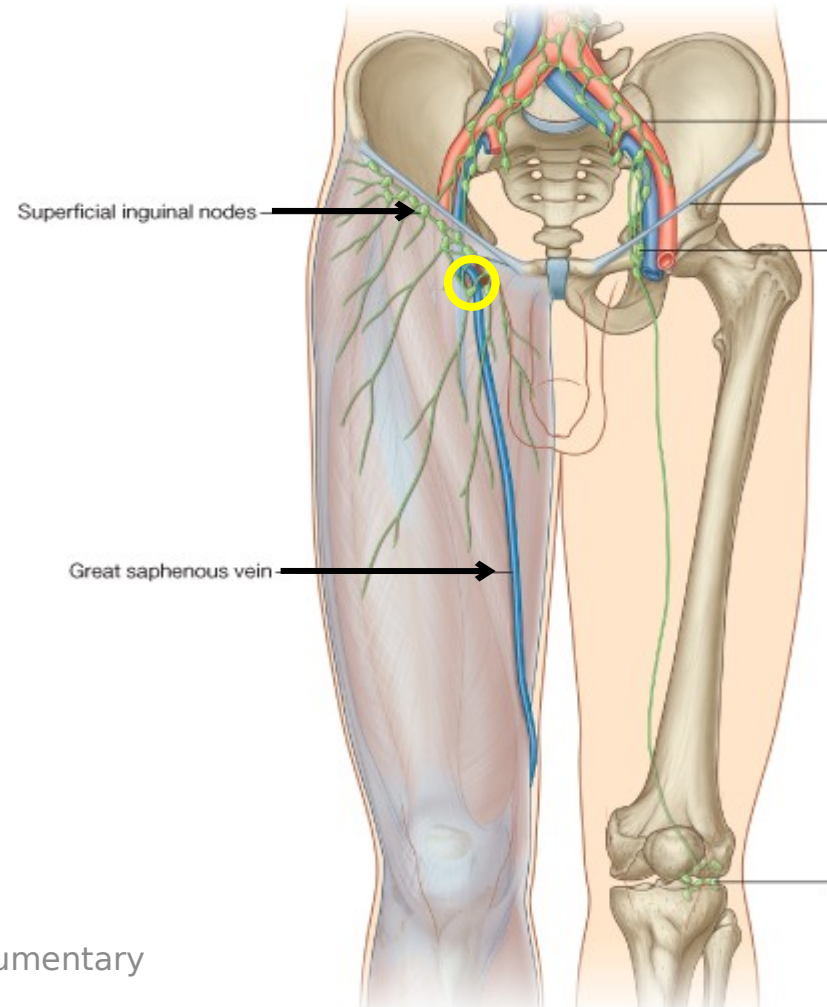

Femoral Triangle



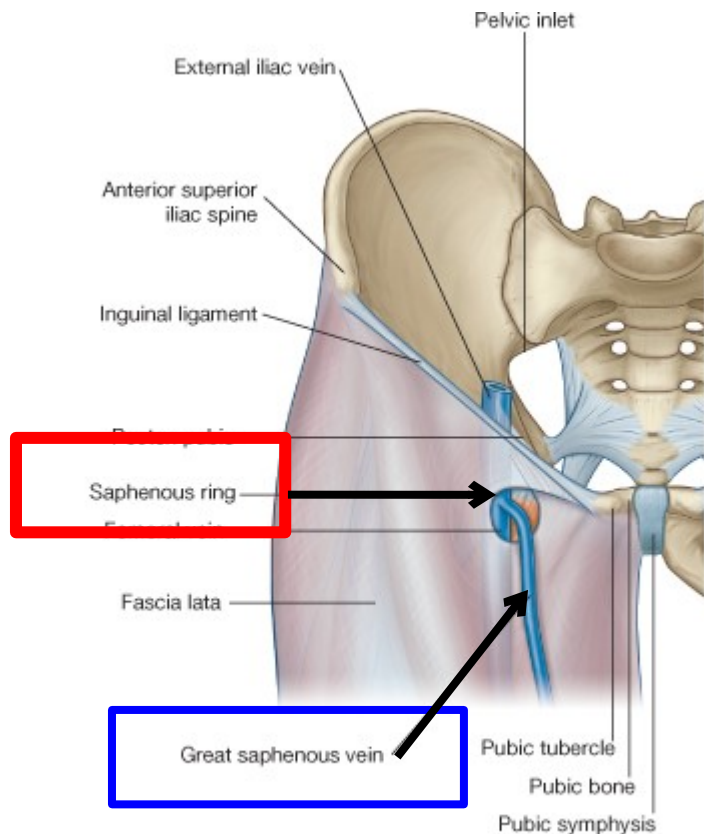

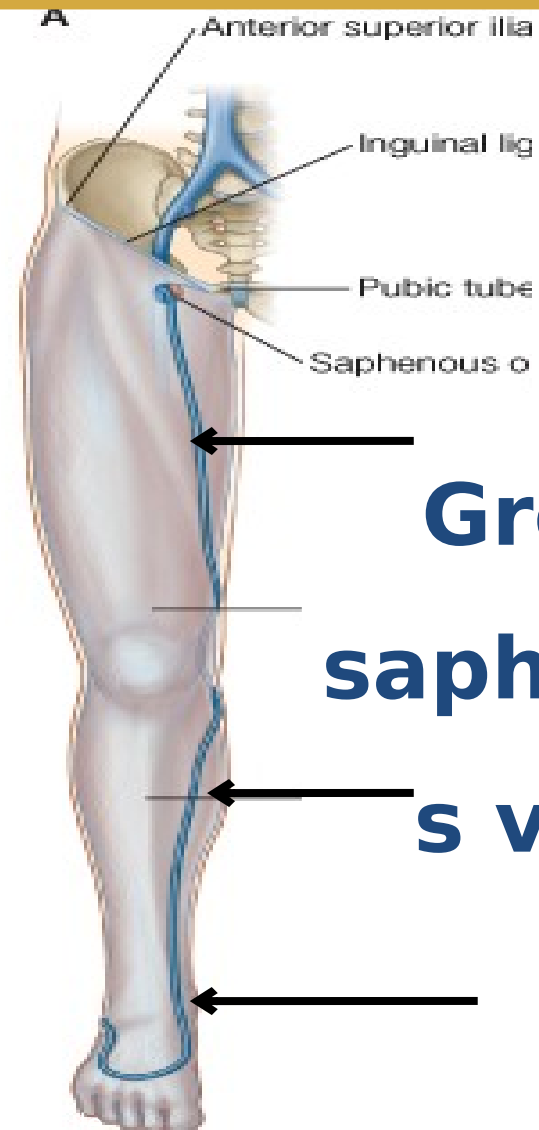

**Great
saphenou
s vein**

Femoral Triangle



* **Definition:** A depressed triangular area that occupies the front of upper 1/3 of the thigh just below the inguinal ligament.

* **Shape:** Triangular in shape, having a base superiorly, an apex inferiorly in addition to medial & lateral borders.

* **Boundaries:** □

Base: The inguinal ligament.

Laterally: The medial border of sartorius.

Medially: The medial border of adductor longus.

Apex: The meeting of the lateral and medial border.

Roof: Is formed of: skin, superficial fascia with its contents & deep fascia containing the saphenous opening).

Floor: Triangular in cross section & is formed of 4 muscles arranged from medial to lateral: □ Adductor longus & pectineus (slope laterally), Psoas major &

Femoral Triangle



Contents of Femoral

1-Femoral **Triang**

artery.

2-Femoral vein.

3-Femoral

sheath.

4-Femoral nerve.

6-Lateral

cutaneous nerve

of thigh

Contents of femoral Triangle



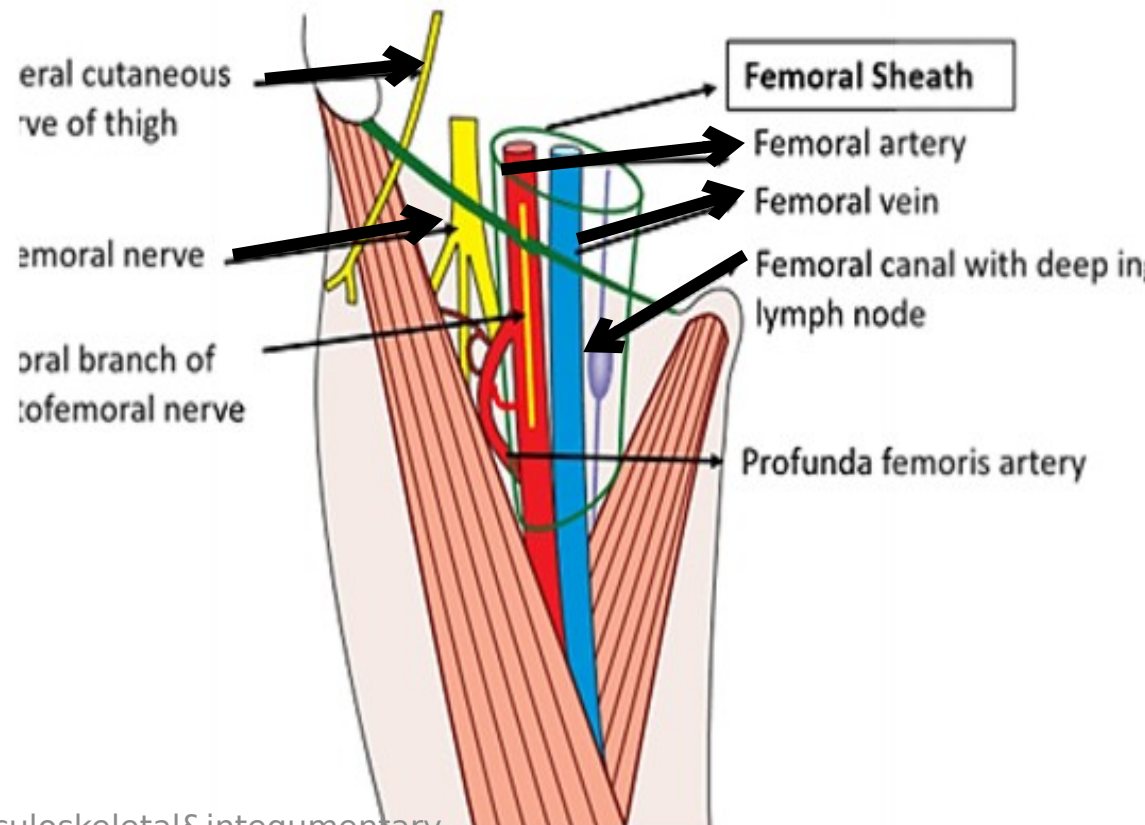

Femoral Triangle



Contents of Femoral angle





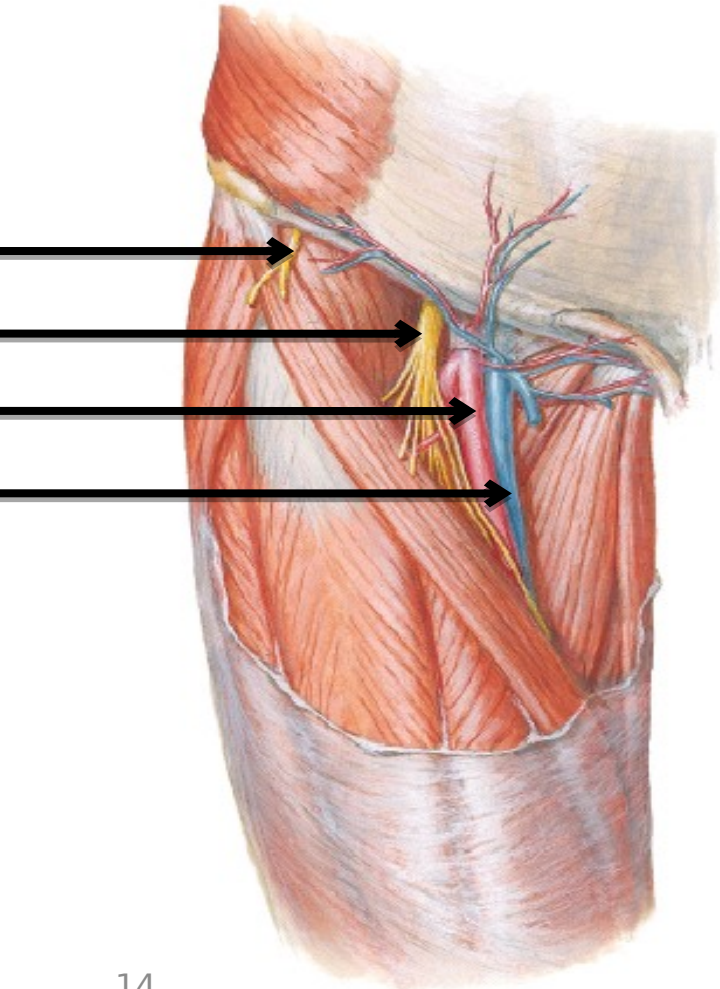

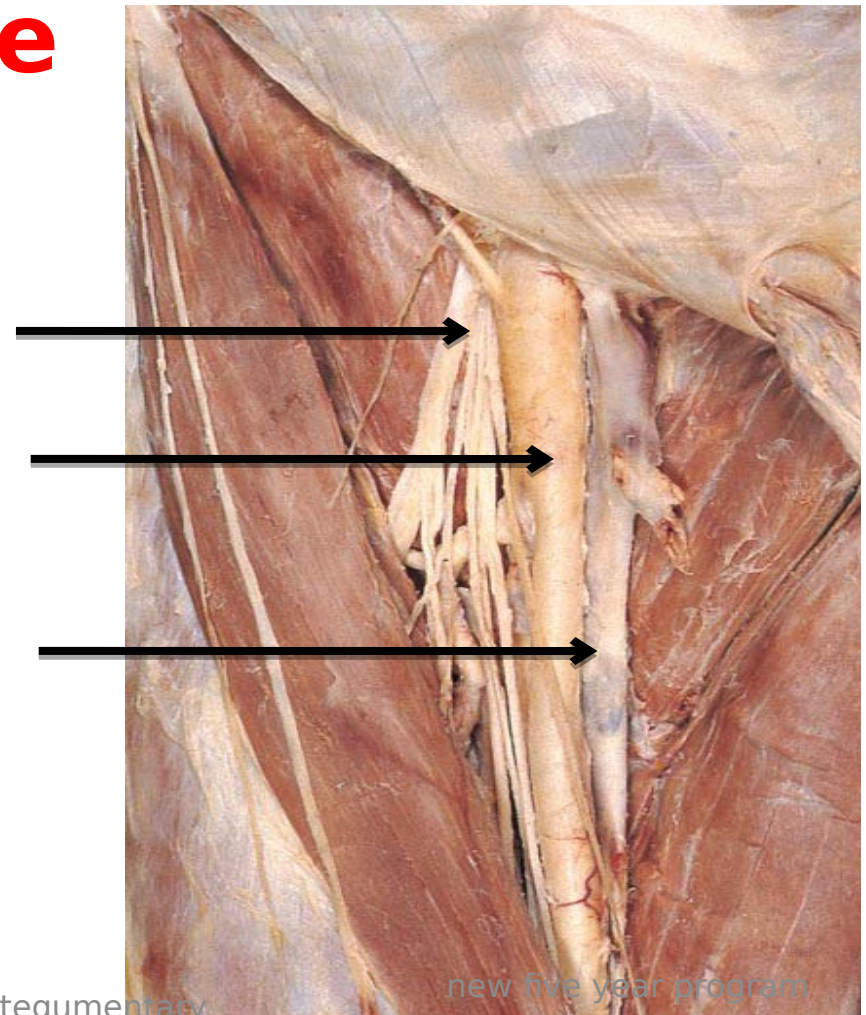

Femoral Sheath

Defintion:

fascial sheath which descends from the lower part of the abdomen to surround the upper part of the **femoral vessels** in the **femoral triangle**.

Function:

It allows easy ,smooth gliding of the femoral vessels during flexion and extension of the

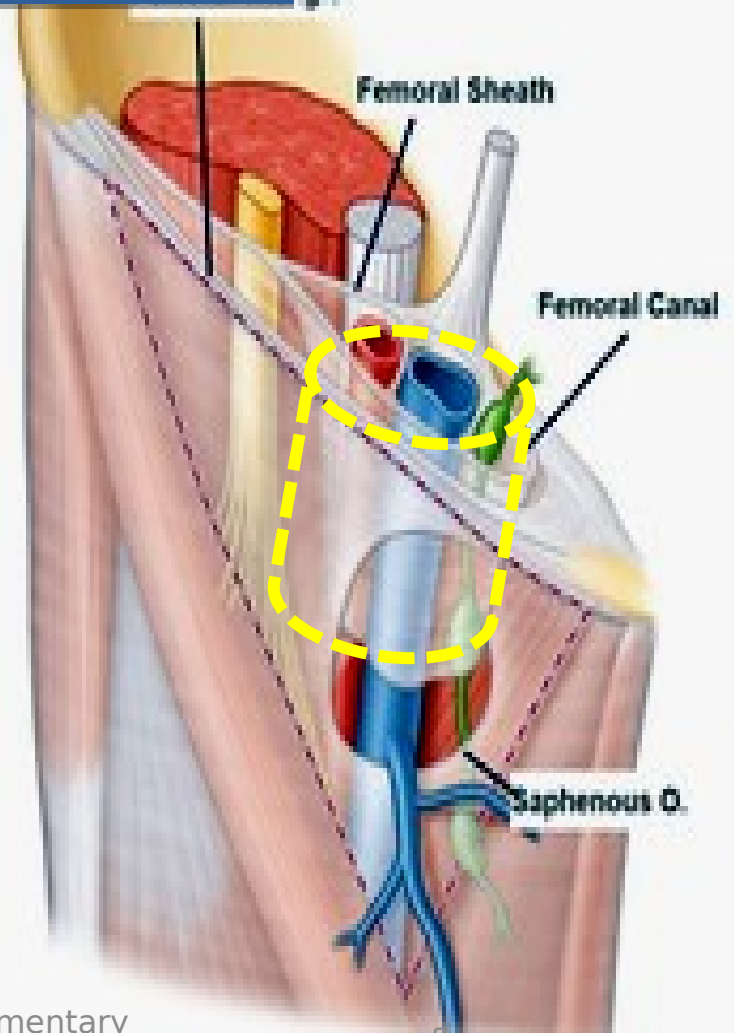

Femoral Sheath

Content:

1. Femoral artery
2. Femoral vein
3. Lymphatics In femoral Canal



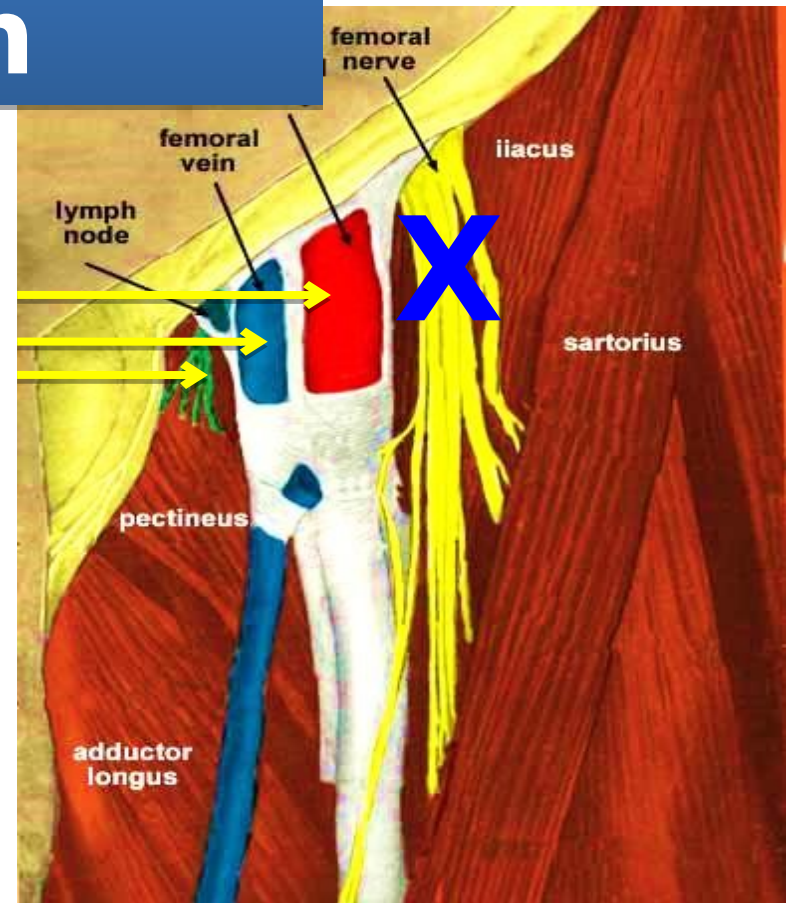

**XX Femoral
Nerve NOT
present in the
sheath**



Femoral Sheath

compartments

1-Lateral compartment

- **femoral artery**
- the femoral branch of genitofemoral nerve.

2-Intermediate compartment: **femoral vein.**

3-Medial compartment: is called **femoral canal**, contains fat & one lymph node.

Contents of femoral Triangle



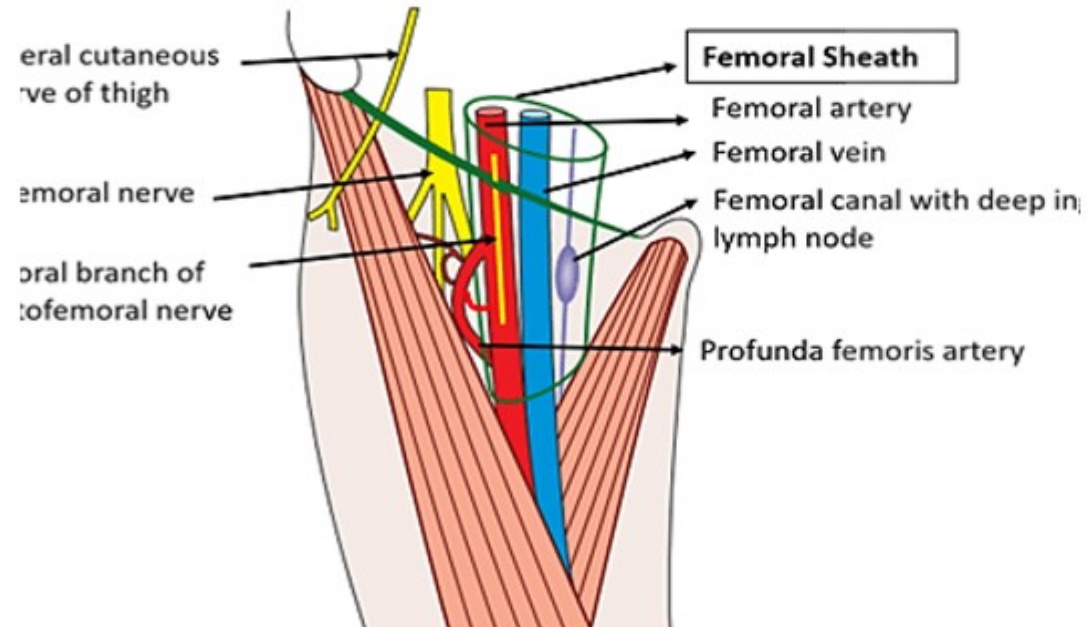

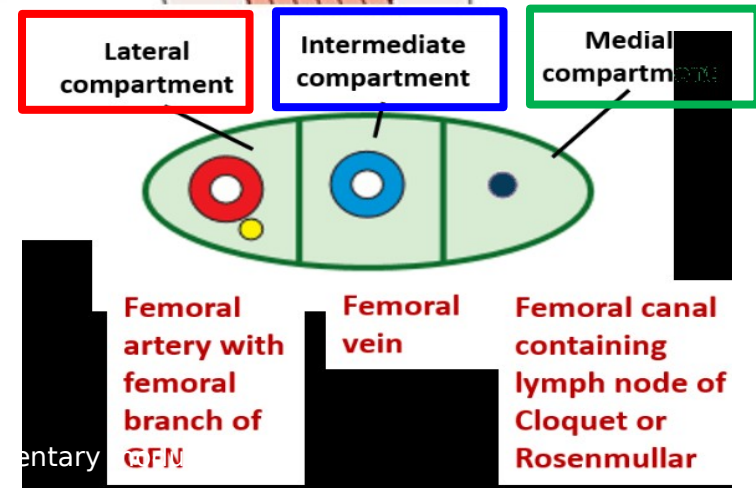

Femoral Sheath



☐ Defintion:

☐ Function:

☐ Contents:

compartments

Femoral canal

It is a potential space which allows distension of the femoral vein which occurs with the increased venous return during muscular exercise.

Contain:

lymph node of Cloquet which drains the glans penis

The femoral ring



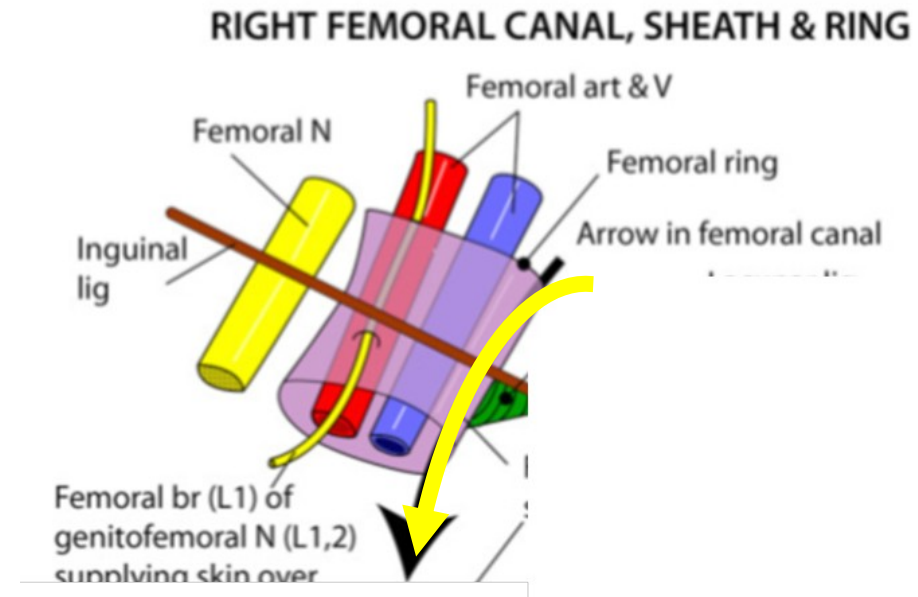

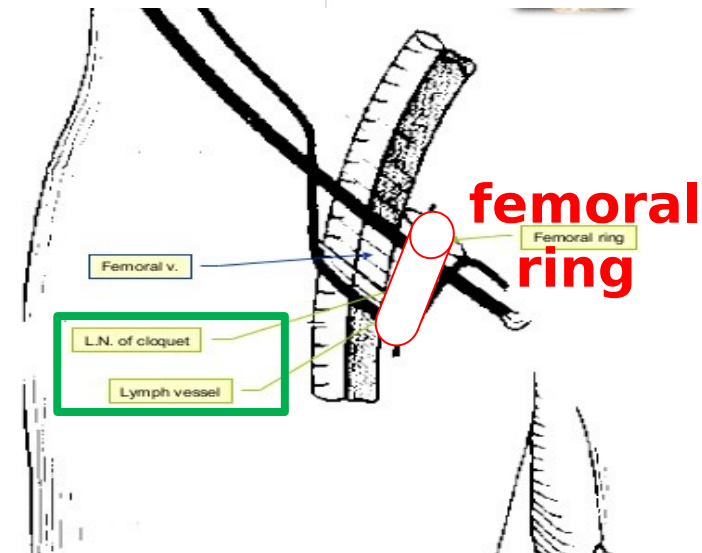

Femoral hernia



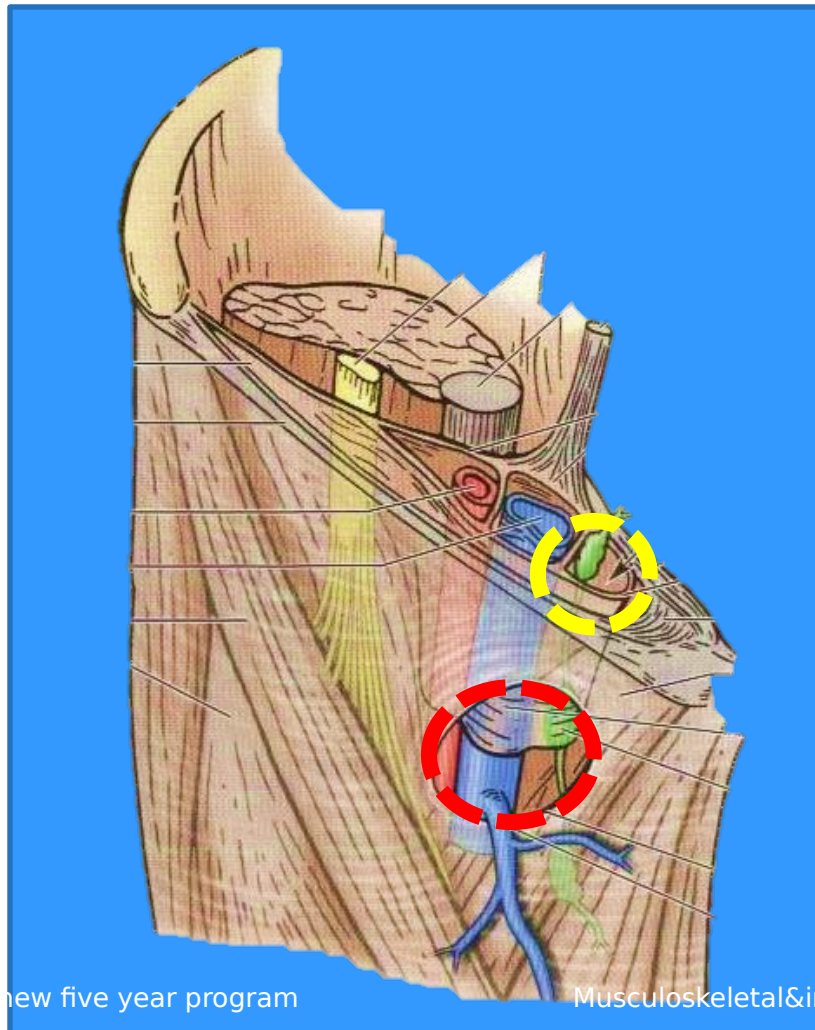

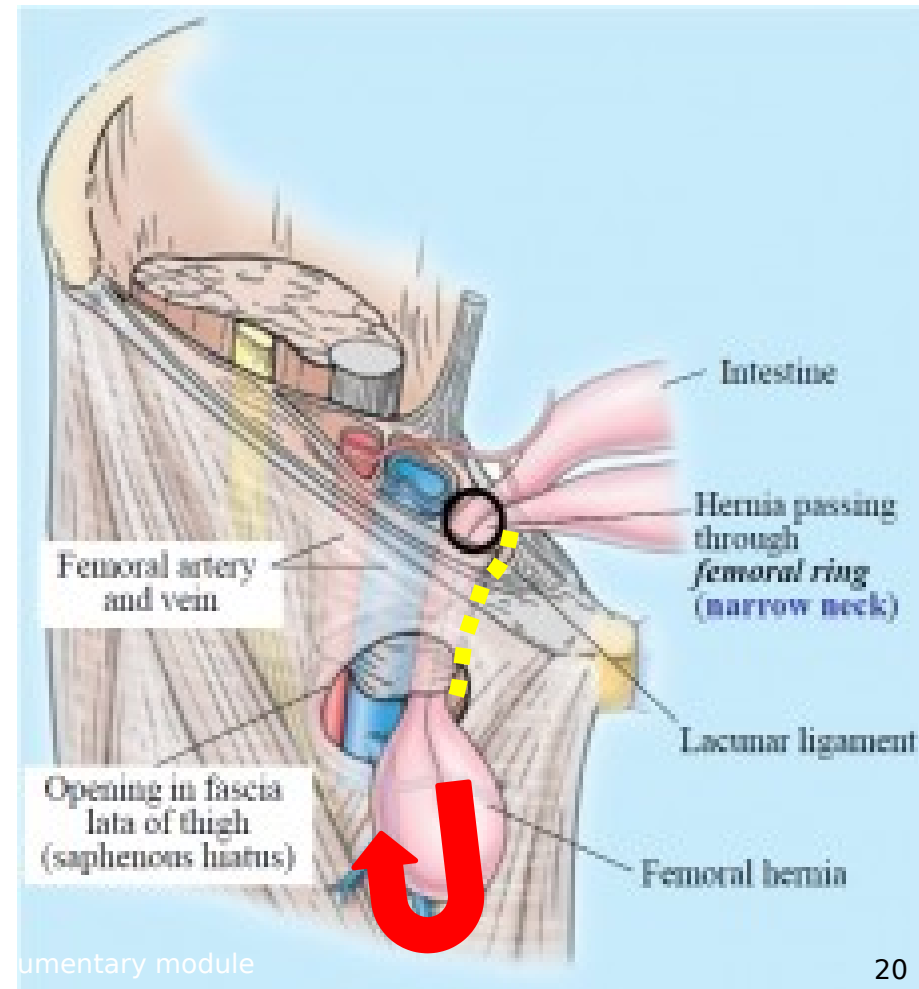

Femoral hernia

Definition:

A protrusion of some of the abdominal contents in a peritoneal sac through the femoral ring & femoral canal into the upper part of the thigh.

Line of descent of the hernia (in the following order):

- 1-** Downwards through the femoral canal.
- 2-** Forwards through the saphenous opening.



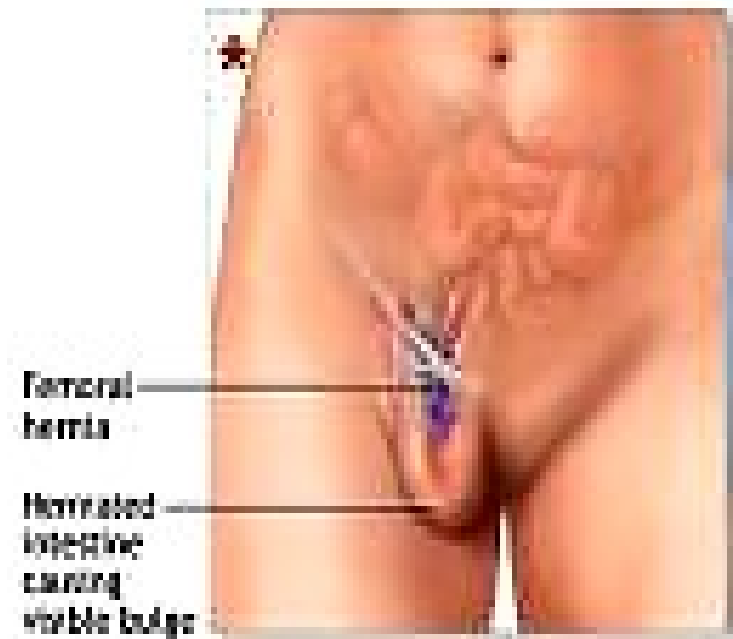

Femoral hernia



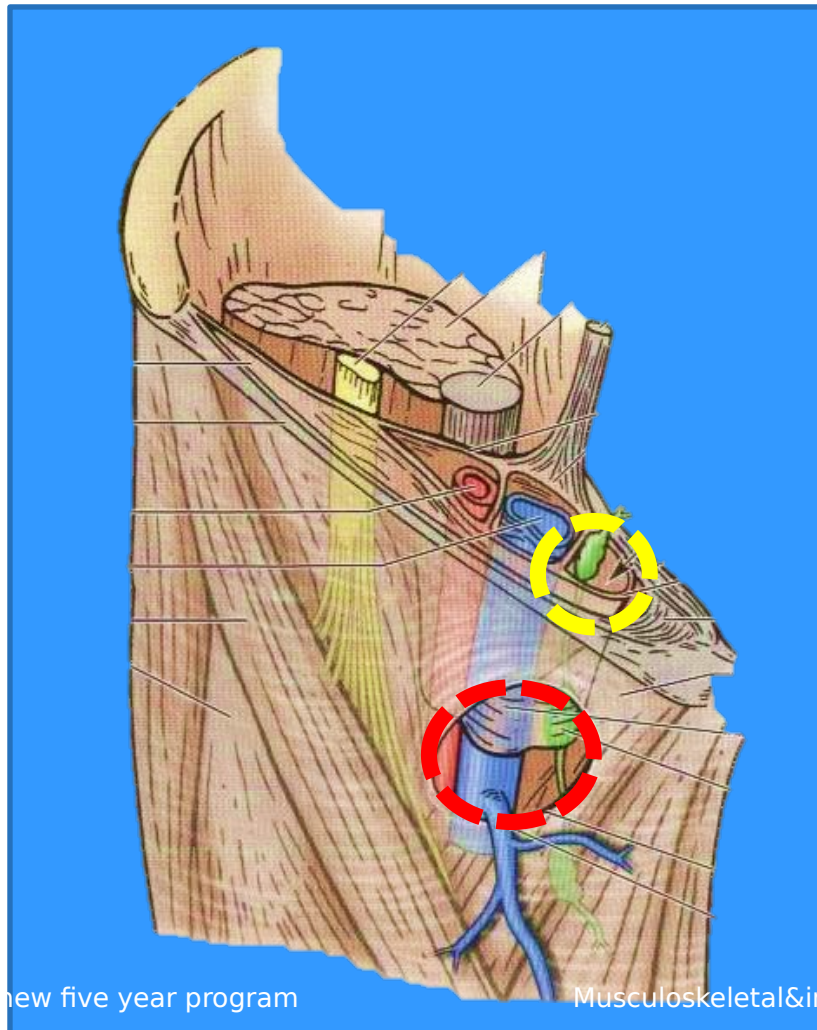

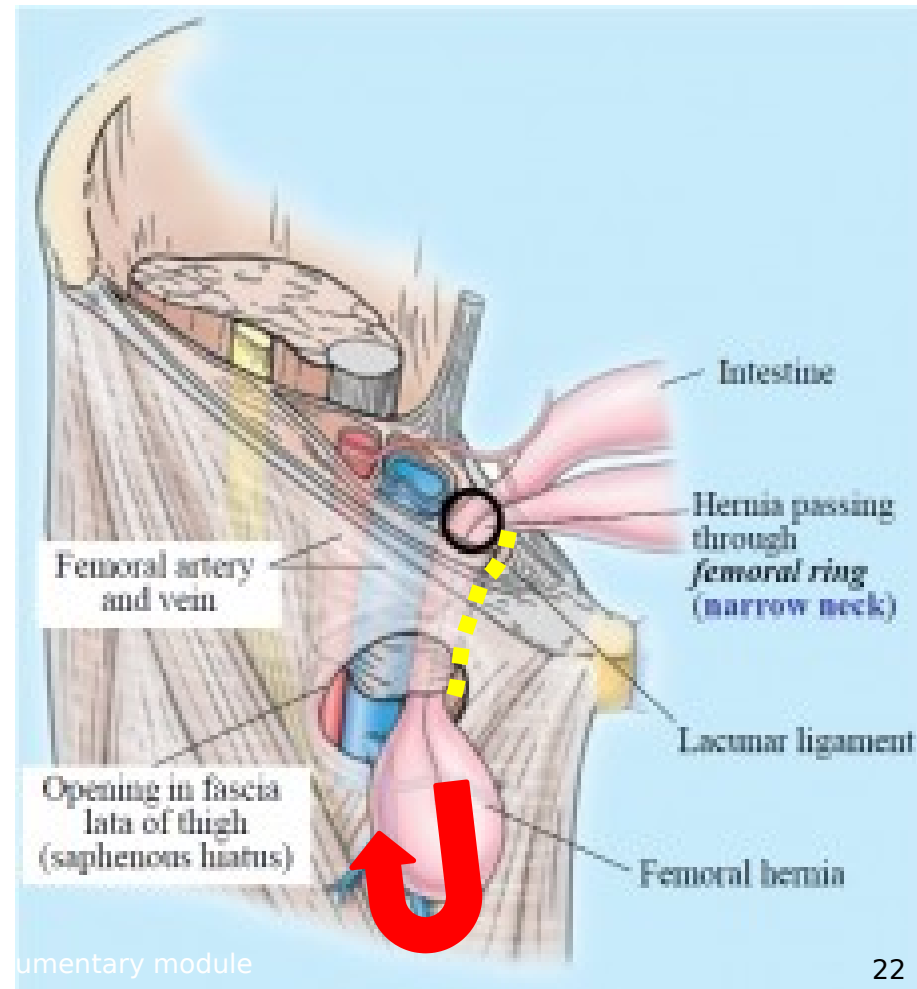

Femoral Artery



Origin:
Continuation
of **external
iliac artery.**



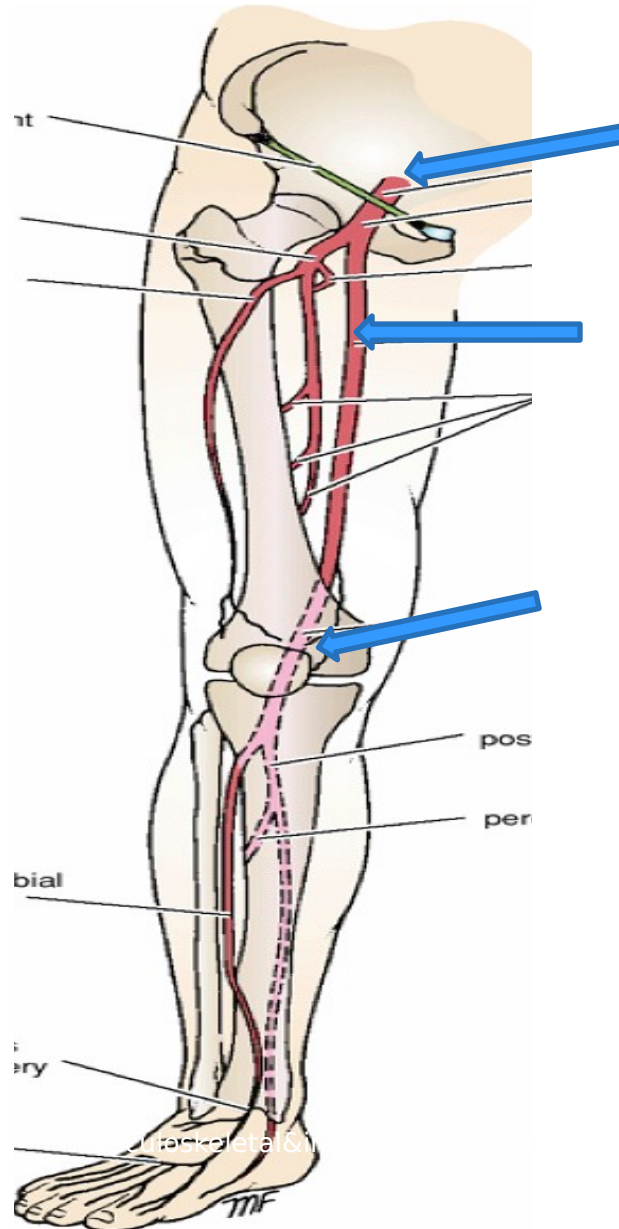

❑ **Termination**
n:

enter the Back
of the knee
and will
continue as ❑
popliteal

Femoral Artery



Origin:

- Continuation of external iliac artery.
- Enters the thigh at the mid inguinal point behind the inguinal ligament

-It represent the main blood supply of the lower limb



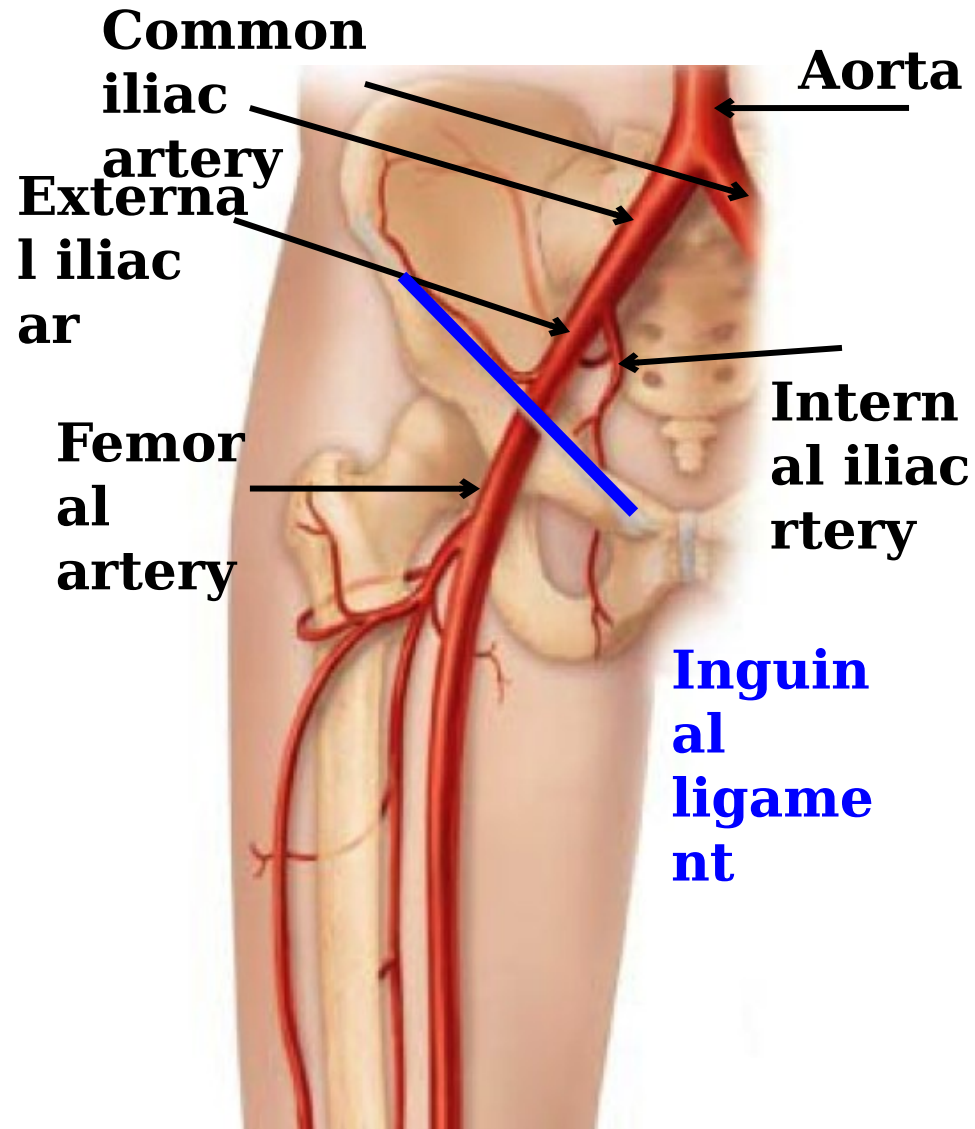

Femoral Artery



❑ **Course:**

- Its upper part lies in the femoral triangle
- Its lower part lies in the adductor canal

❑ **Termination:**

It pass through adductor opening to enter the Back of the knee and will continue as

❑ **popliteal artery**



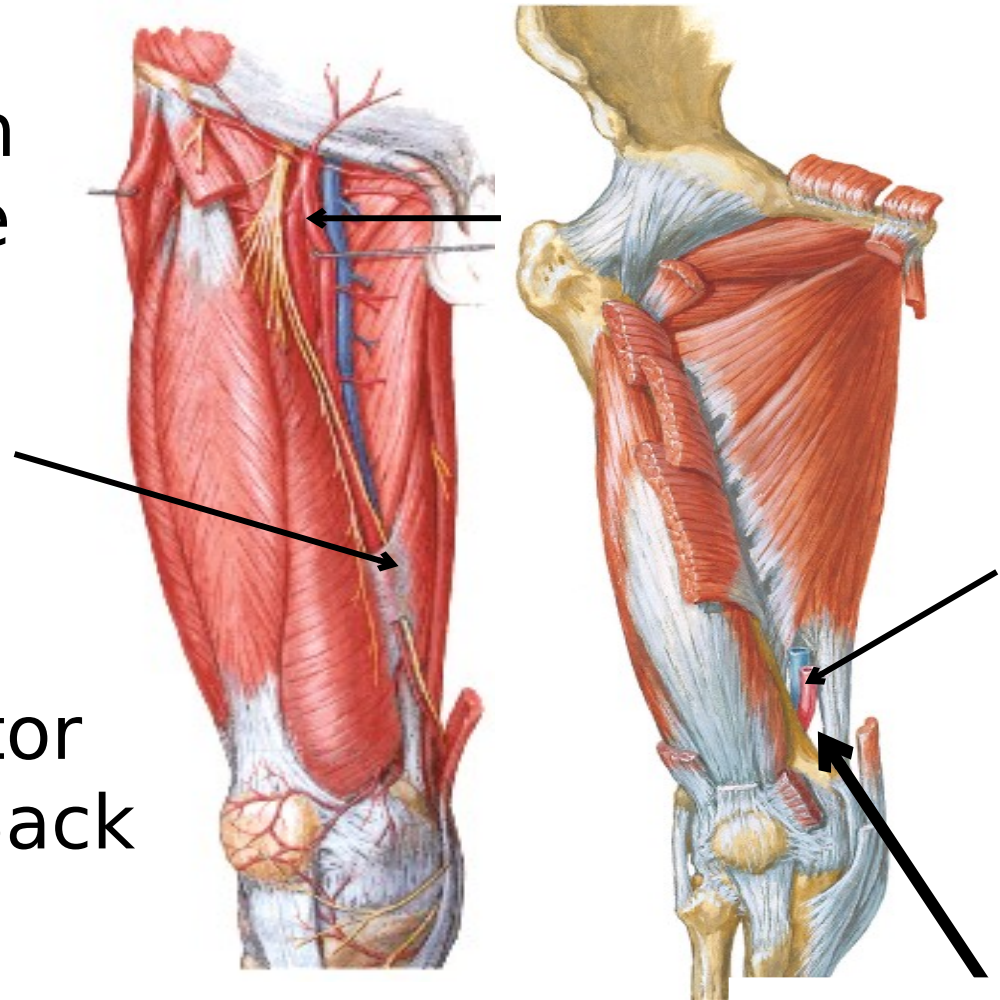

Netter atlas of Anatomy

adduct
or

Femoral Artery



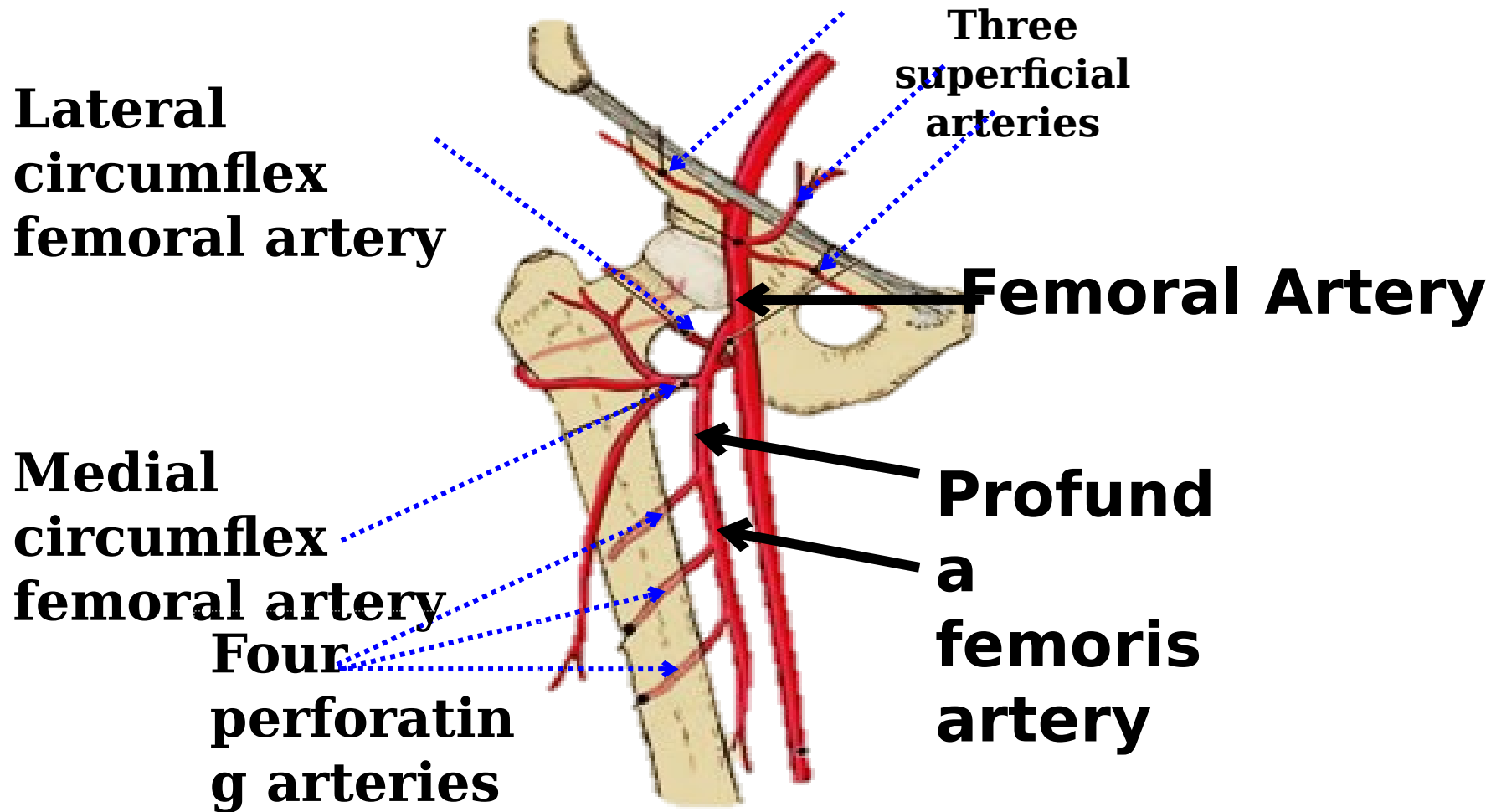

- **Applied anatomy:**

Femoral pulse can be felt just below inguinal ligament
midway between ASIS and
symphysis pubis

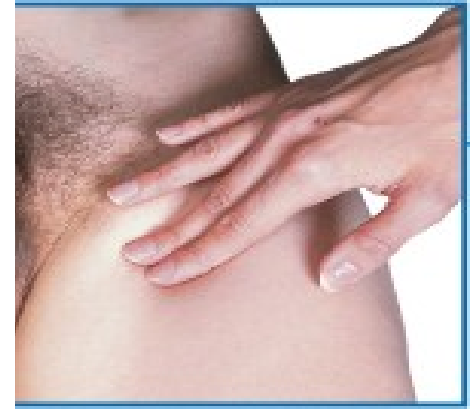

Femoral pulse

- **first aid**

To control hemorrhage
from lower limb □

- digital pressure against
head of femur
- applying a tourniquet
at the middle of the
thigh

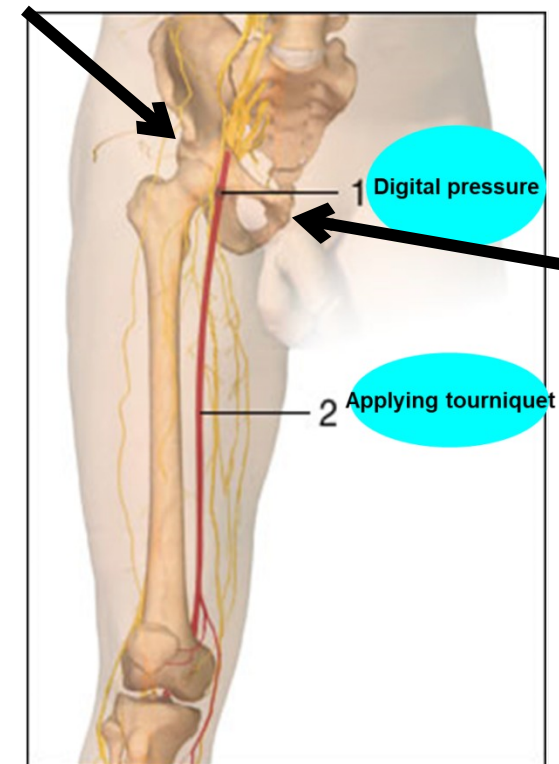

Femoral vein



Tributaries

Great saphenous v
Profunda femoris v



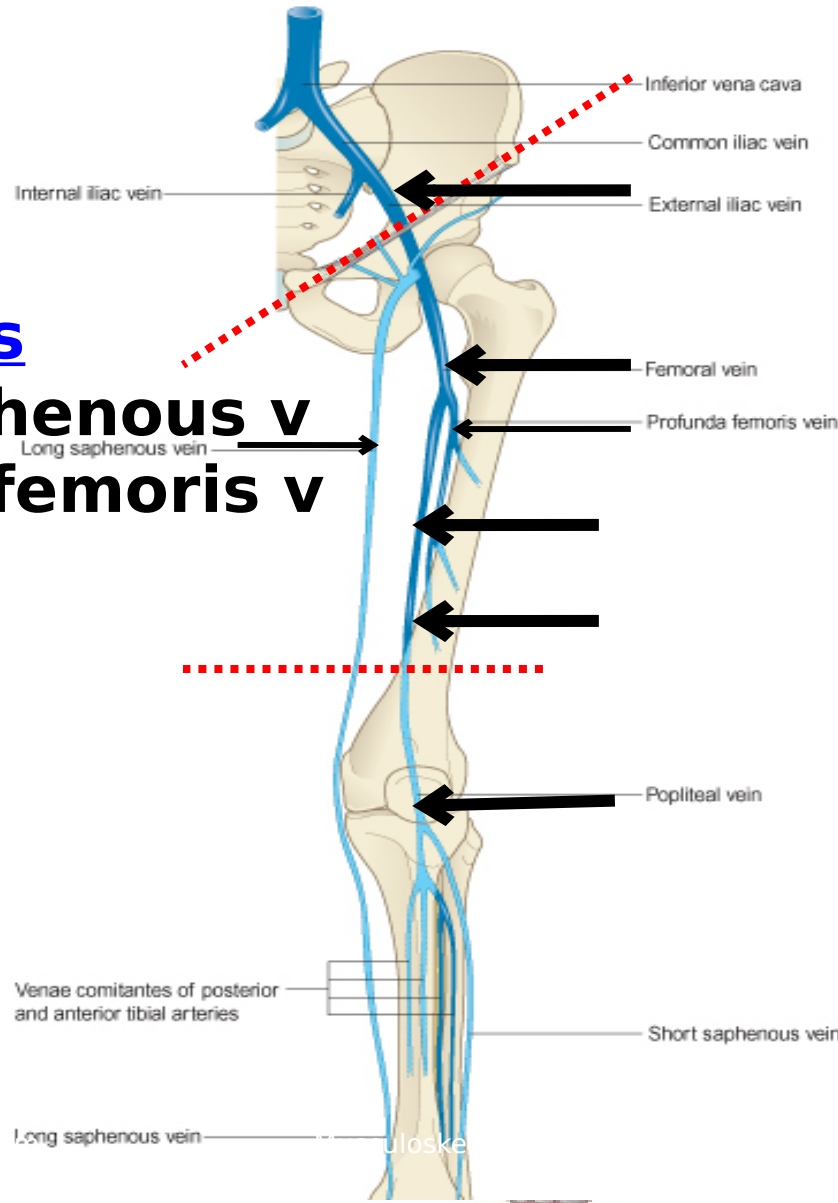

- **Ends:** becomes external iliac vein

Origin:
continuation
of popliteal
vein
at opening in
adductor

Femoral nerve



ventral rami of L2,3,4

- ❑ It is a branch of the lumbar plexus.
- ❑ It descends to the front of the thigh in the groove between the iliacus & psoas major
- ❑ The main nerve supply of the anterior compartment of the thigh



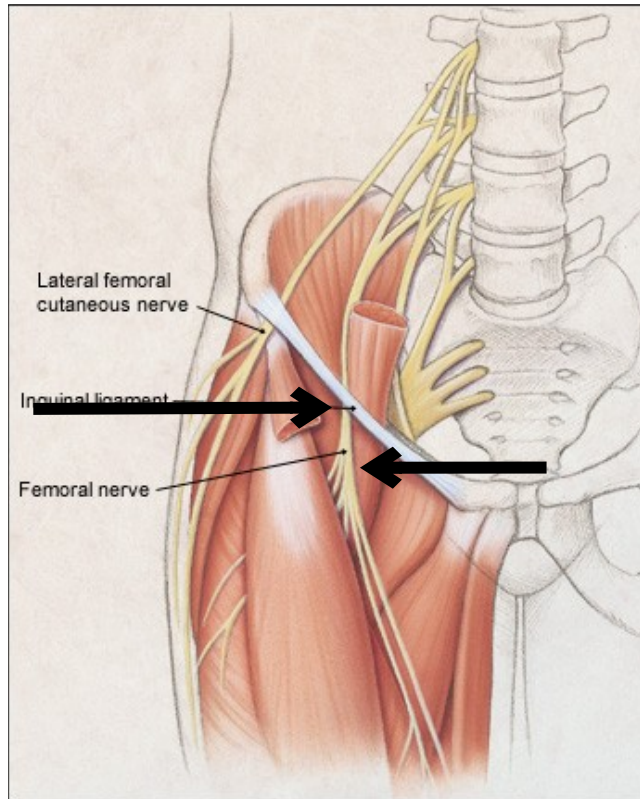

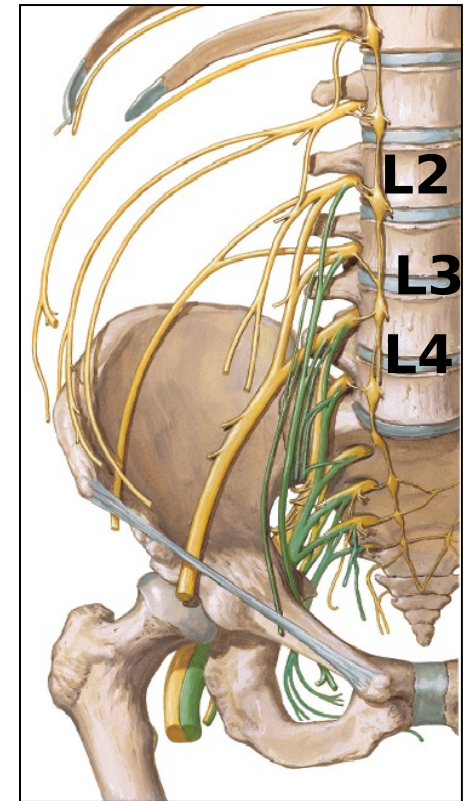

Netter atlas of Anatomy

Femoral nerve

Sensory	Motor	
	iliacus and pectineus	<u>Trunk</u>
medial and intermediate cut. ns	sartorius muscle	<u>-Anterior division</u>
saphenous nerve	quadriceps femoris muscle	<u>-Posterior division</u>

Femoral nerve



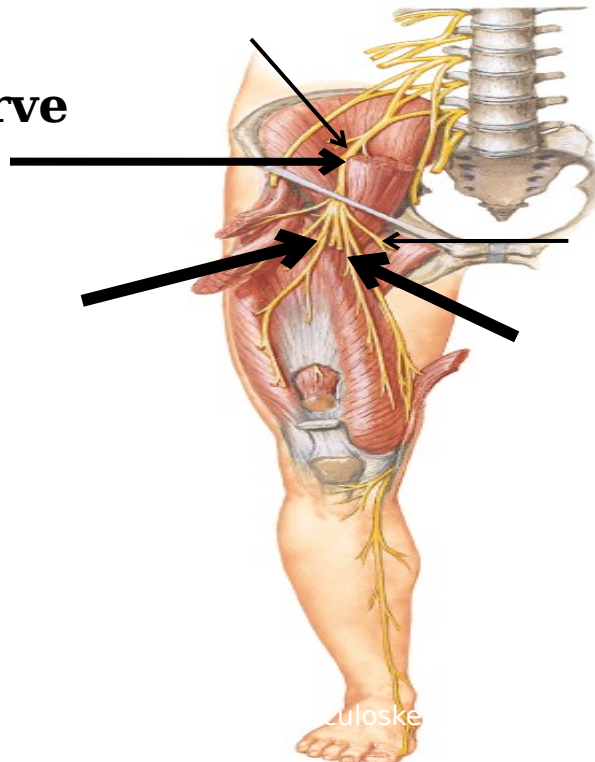

Netter atlas of Anatomy



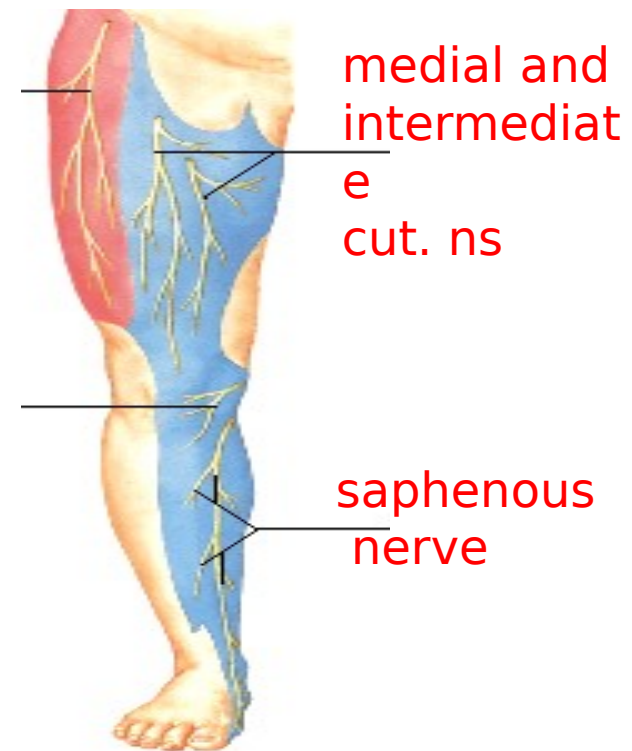

Netter atlas of Anatomy

Lecture Quiz



- a) Enumerate boundaries and contents of femoral triangle
- b) Describe root values and muscles supplied by femoral nerve

SUGGESTED TEXTBOOKS



Clinical Anatomy by Regions, 9th edition,
2011, Snell RS, Lippincott, Williams and
Wilkins

Atlas of Human Anatomy, 6th edition,
2014, Netter F.H.

Gray's Anatomy for students, 2nd edition,
2011, Drake R. et al, Churchill & Livingstone

Thank You

The image features the words "Thank You" in a stylized, hand-drawn font. The letters are filled with a brown, textured pattern. The word "Thank" is in a cursive-like script, while "You" is in a more upright, blocky style. The text is surrounded by several spiral patterns in brown and yellow, scattered across the white background.